

## CASE REPORT

## Neurofibroma of the Vagus Nerve in the Cervical Portion

Matejcik V<sup>1</sup>, Steno J<sup>1</sup>, Haviarova Z<sup>2</sup>, Mravec B<sup>3</sup>

Department of Neurosurgery, Derer,s Faculty Hospital, Comenius University, Bratislava, Slovakia.  
 uenmrav@savba.sk

**Abstract:** *Objective:* Neurofibromas of the vagus nerve on the neck are very rare. They are asymptomatic, slowly growing. We have seen only one case of neurofibroma of the vagus nerve in the mentioned location during last 22 years.

*Clinical presentation:* 33-years old patient with negative family history. She has observed increasing swelling on the right side of the neck for about 2 years. She complained of the disorders of swallowing, expectoration, aspiration episodes, stridor, intermittent palpitations, breathlessness, frequent airway infections. Magnetic resonance (MR) and angiography (AG) showed expansion in the mentioned location.

*Conclusion:* We present our experiences with neurosurgical management of neurofibroma of the vagus nerve in the cervical portion using microscopic technique. We found only 9 described cases of surgical treatment of the neurofibroma of the vagus nerve in the neck location in available literature till 2007 (Fig. 6, Ref. 9). Full Text (Free, PDF) [www.bmj.sk](http://www.bmj.sk).

Key words: neurofibroma, nervus vagus.

### Diagnosis

A visible, well-bounded palpable expansion with a dimension of 11.5x5 cm was observed on the right side of the neck. We have not detected coffee spots on the skin. Electromyographic examination showed paresis of plicae vocalis L.dx. Carotid angiography excluded a tumour of carotid wall (Fig. 1). We observe low T1 signal (Fig. 2) and high T2 (Fig. 3) on MRI. MR showed a deviation of the common and internal carotic arteries and of internal jugular vein ventromedially. According to MR the tumour outgrew the vagus lumen. Oppression of the carotic artery was more evident on coronal scans while ventromedial compression of internal jugular vein on axial ones. Histological examination (Fig. 4) showed that the typical features of neurofibromatous tumour are spiral cells and highly collagenised stroma.

### Resection

The patient has been informed before the surgery on the nature of surgical solution and on potential complications.

The neck was in horizontal position during the surgery. M. sternocleidomastoideus was transferred out of longitudinal sec-

tion laterally and the tumour was uncovered consequently. Preparation and surgical removal of the tumour were done with caution due to intimate relation of the nerve to the adjacent structures. The tumour was whitish-brown, with smooth surface and rubber consistence and was ingrown in the cicatricial fibrotic tissue. The expansion has spread approximately 1 cm from cranial base below the carotid bifurcation and enlarged lymphatic nodes were present. We have been clarified n. hypoglossus and cut out m. digastricus. Following the vessel identification the tumour of the vagus nerve was gradually separated and identified under the microscope. Virtually the whole lumen was infiltrated. Removed neurofibroma (Fig. 5) had dimensions of 10x4 x 1.4 cm. Both stubs were treated by reconstructive surgery.

Removal of neurofibroma of the vagus nerve using internal decompression is considered by some authors (1, 2, 3) as more effective. Capsula preservation ensures prevention of the neck structure damage.

Although under the microscope, a blunt preparation is dangerous.

Temporary bradycardia and hypotension were observed during the preparation in the vicinity of the bifurcation. Right vocal cord paralysis persisted in the postsurgical period.

The patient has been discharged after 10 days; after 8 months she indicates regression stridor, dysphagia and breathlessness. She does not indicate weight loss; pulmonary complications; EMG showed persisting right vocal cord paralysis.

### Discussion

Neurofibromas of the vagus nerve on the neck are extremely rare (2, 4, 5). They belong to benign tumours of nerve sheaths. Generally they are incorporated in the tumour and have fusiform

<sup>1</sup>Department of Neurosurgery, Derer,s Faculty Hospital, Comenius University, Bratislava, Slovakia, <sup>2</sup>Institute of Anatomy, Faculty of Medicine, Comenius University, Bratislava, Slovakia, and <sup>3</sup>Institute of Experimental Pathophysiology, Faculty of Medicine, Comenius University, Bratislava, Slovakia

**Address for correspondence:** V. Matejcik, MD, PhD, Dept of Neurosurgery, Derer,s Faculty Hospital, Comenius University, Limbova 5, SK-833 05 Bratislava, Slovakia.  
 Phone: +421.2.59542532, Fax: +421.2.59543532

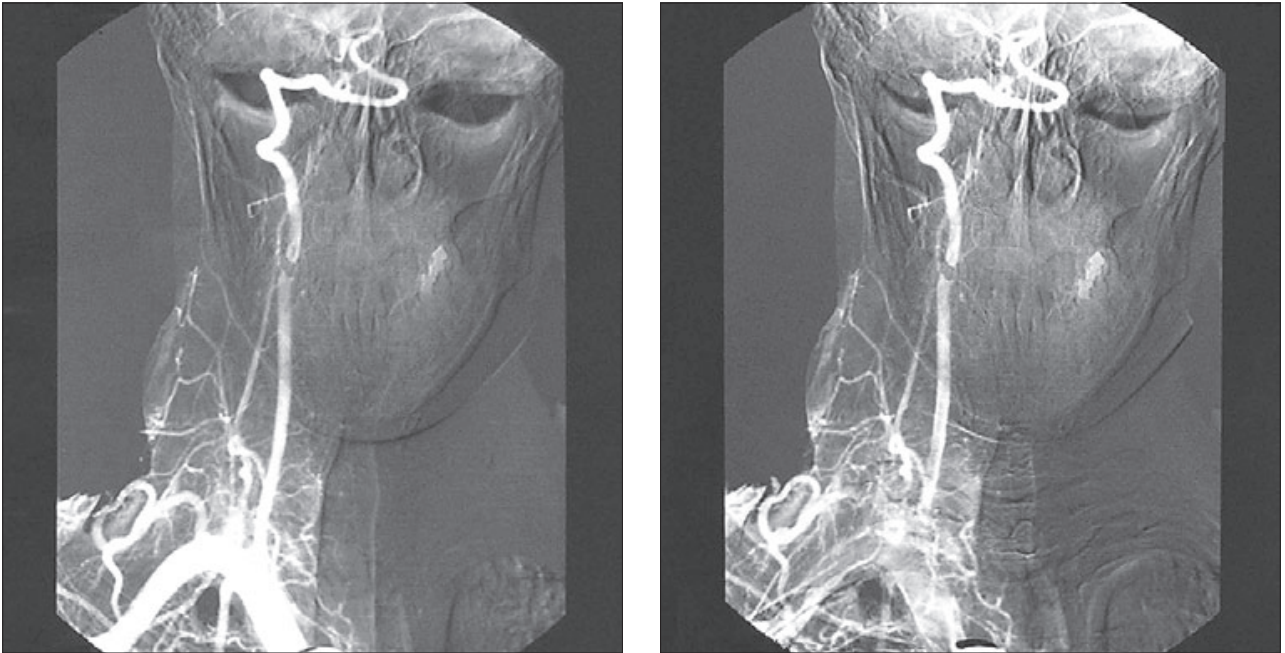

Fig. 1. Common carotid angiogram, location of the tumor in relation to the carotid vessels.

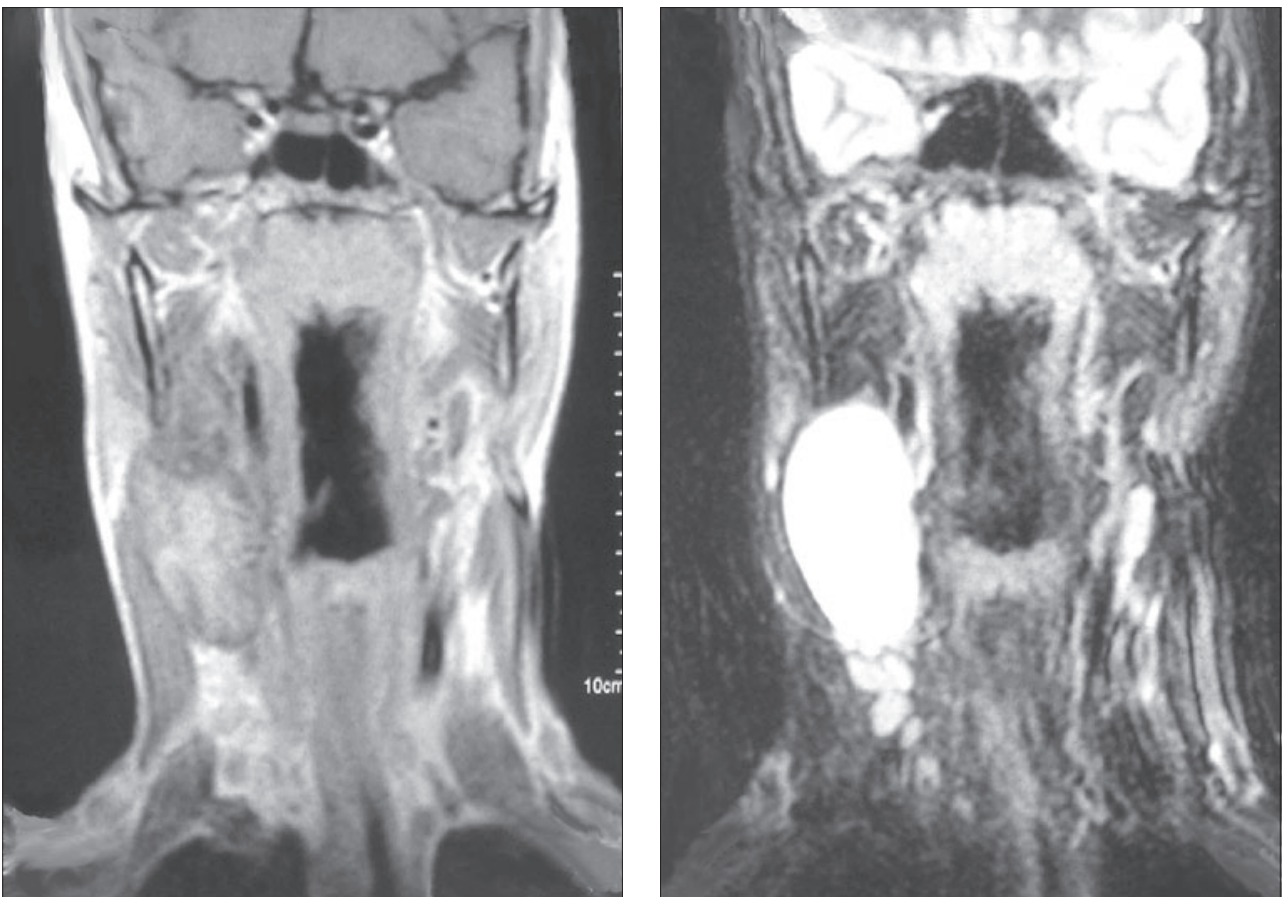

Fig. 2. Sagittal view of the patient's MRI scan, showing location of the tumor.

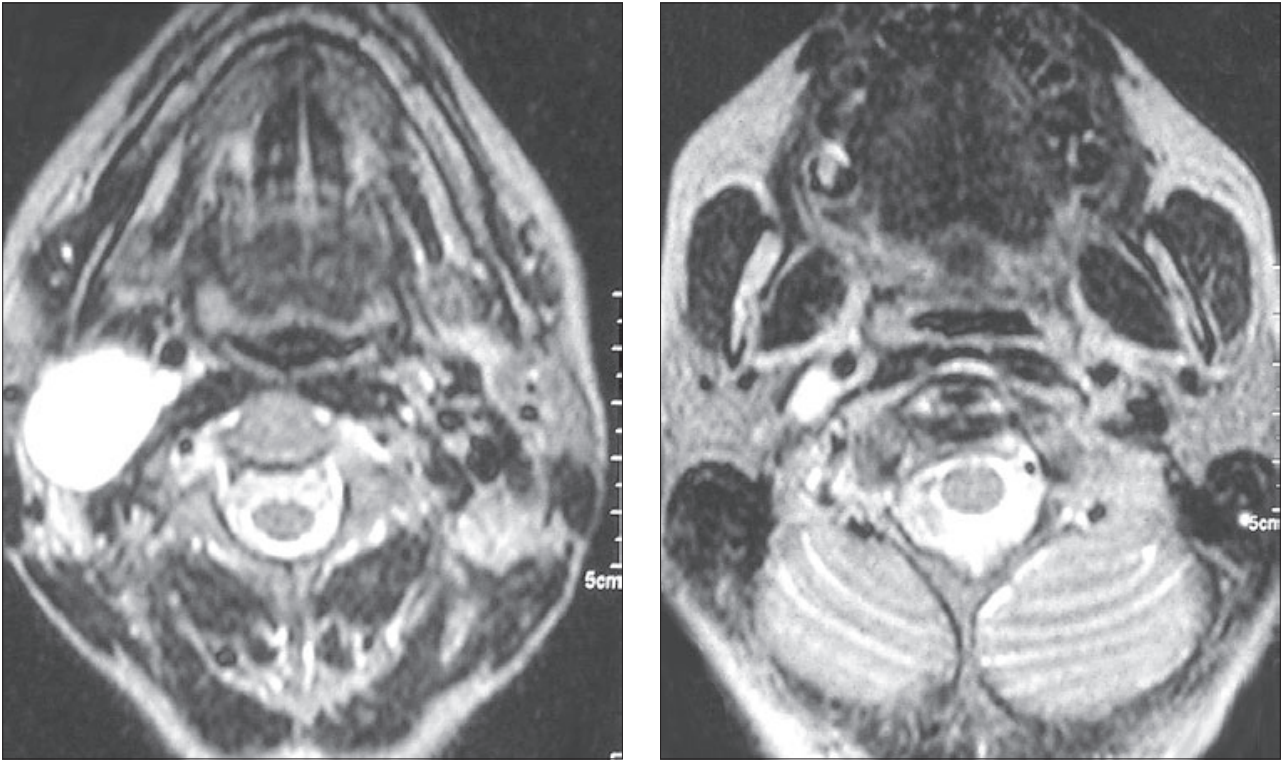

Fig. 3. MR axial T1 and T2 weighted MRI scan.

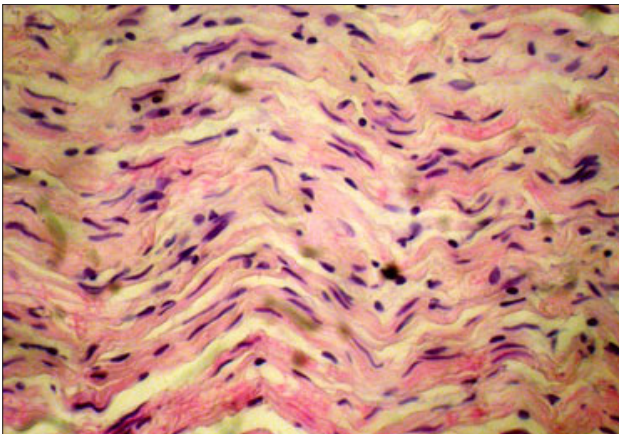

Fig. 4. Typical features (characteristics) of a neurofibroma.

configuration as if the nerve was coming out of the nerve trunk (3, 6, 7). Neurofibromas of the vagus nerve are usually avascular, without an own capsule. They are surrounded by a capsule which is an elongation of the neurolemma. They grow slowly, are painless and cause no clinical symptoms for a long period and therefore they are observed at first by ENT doctors (otorhinolaryngologists) and general surgeons, however neurosurgeons must recognize and treat them (3). Neurofibromas of the vagus nerve occur most frequently between 20–40 years of age in equal proportion between men and women.

Probable neurofibroma precursor – perineurial fibroblast – comes from embryonic more primitive neuroectodermal cells than Schwann's cells and their precursors. Their origin upgrows much more frequently from motoric fascicle or fascicles (3). Hence the neurofibroma removal is much more difficult than that of schwannomas (5).

In the case of small neurofibromas operated early in their development there are fewer fascicles outgrown and dissection is easier in comparison with large and old lesions where the whole nerve lumen may be outgrown in certain range.

Although they are generally benign, there were observed also malignant cases (5, 8, 9).

They often cause vocal cord plegia. Diagnostic gold standard is MR examination (1). Biopsy is contraindicated because of bleeding, adhesions, enclosed tissue layers and consequently difficult preparation of the surgery. The patient was after the surgery regularly followed by a neurosurgeon, ENT and neurologist. Currently, 12 months after the surgery, she indicates regression of stridor (despite EMG results), swallowing and breathlessness disorders. Stridor is persistent. Control MRI (Fig. 6) did not show any residual tissue, or tumour relapse. Electromyography examinations show persistence of paresis of plicae vocalis L.dx.

#### Conclusion

Neurofibromas are relatively radiosensitive. Their removal is indicated mainly in early stages. Neurofibromas of the vagus nerve



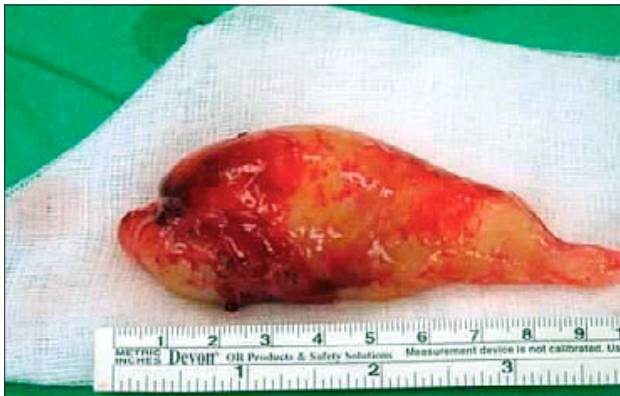

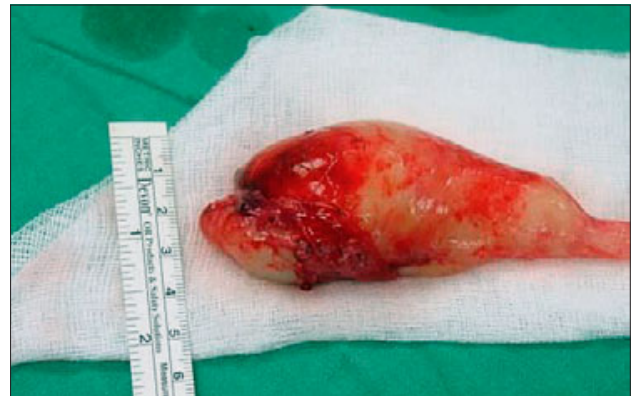

Fig. 5. Macroscopic view of the tumor, maximal length 10 cm, width 4 cm.

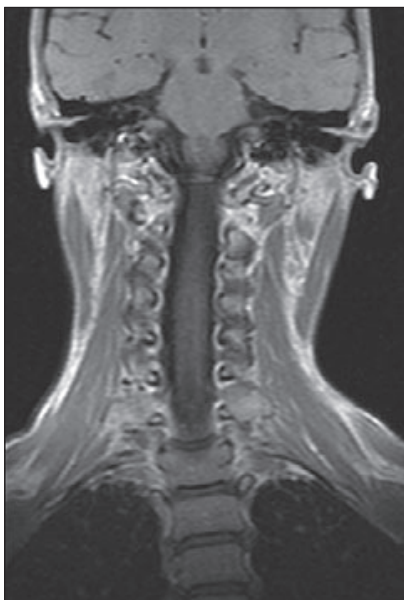

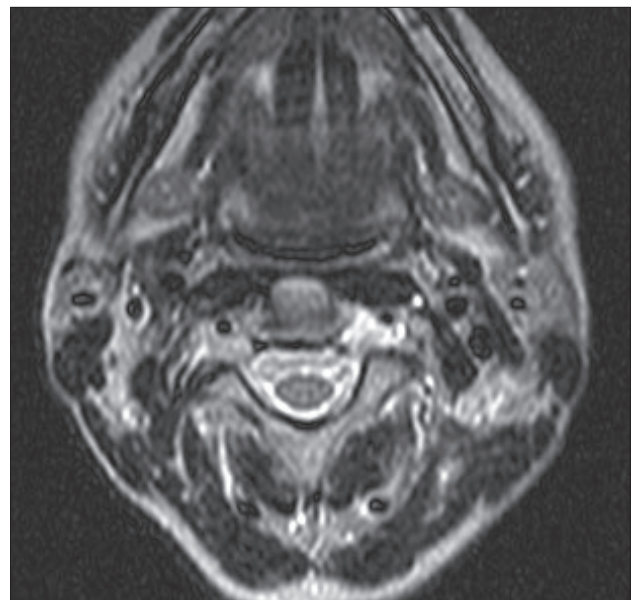

Fig. 6. MRI of the neck after operation. Condition after the vagus nerve neurofibroma extirpation reg colli 1.dx.

on the neck are rare. Epidemiologic characteristics, presentation, differential diagnostics and treatment are discussed. For postsurgical period, neurosurgical, neurologic and ENT monitoring is necessary.

## References

1. Chennupati SK, Schipor I, Mirza N. Microdebrider de compression of schwannoma: a novel method of excising a neck mass. *Laryngoscope* 2006; 116 (11): 2086–2088.
2. Gali J, Almadori G, Paludetti G, Rosignoli M, Corina L, Ieraci A. Plexiform neurofibroma of the cervical portion of the vagus nerve. *J Laryngol Otol* 1992; 106 (7): 643–648.
3. Gilmer-Hill HS, Kline DG. Neurogenic tumors of the cervical vagus nerve: report of four cases and review of the literature. *Neurosurgery* 2000; 46 (6): 1498–503.
4. Green JD Jr., Olsen KD, DeSanto LW, Scheithauer BW. Neoplasms of the vagus nerve. *Laryngoscope* 1988; 98 (6 Pt 1): 648–654.

5. Kline DG, Hudson AR (Eds). *Tumors involving nerve*, in *Nerve Injuries: Operative Results for Major Nerve Injuries, Entrapments, and Tumors*. Philadelphia, W. Saunders Co., 1995, p. 525–574.
6. Ozcan M, Runcel U, Unal A, Erdogan A, Han D, Nalca Y. Concomitant vagal neurofibroma and aplasia of the internal carotid artery in neurofibromatosis type 1. *Ear Nose Throat J* 2000; 80 (10): 730–732, 734, 737.
7. Peetermans JF, Van DE, Heyning PH, Parizel PM, Martin JJ, Forton GE, Vanmaele RG, Valcke HH, Marquet JF, Deschepper AM. Neurofibroma of the vagus nerve in the head and neck: a case report. *Head Neck* 1991; 13 (1): 56–61.
8. Rao PM, Madden RE, Cortes LE, Rosenstock A. Malignant schwannoma of the vagus nerve: A case report and review of the literature. *J Surg Oncol* 1982; 19 (3): 132–135.
9. Sharma S, Abbott RI, Zagzag D. Malignant intracerebral nerve sheath tumors: A case report and review of the literature. *Cancer* 1998; 82 (3): 545–552.

Received June 2, 2008.  
Accepted August 20, 2008.